Regional Anesthesia Upper Extremity

Axillary approach

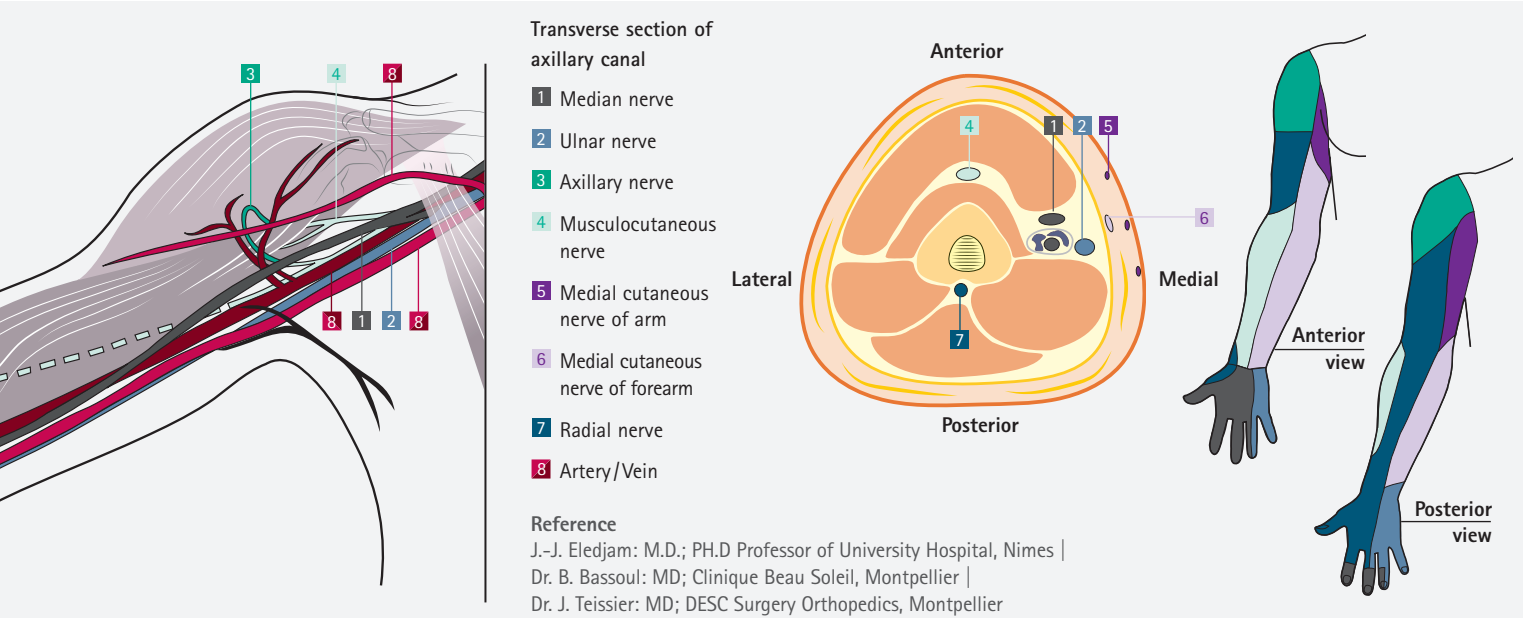

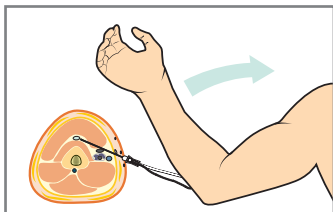

Motor response to musculocutaneous nerve stimulation



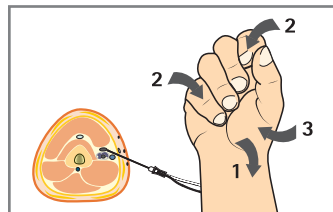

Motor response to median nerve stimulation

- 1 | Wrist flexion
- 2 | Fingers' flexion
- 3 | Thumb opposition



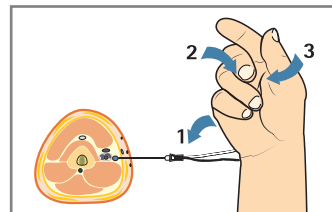

Motor response to ulnar nerve stimulation

- 1 | Ulnar deviation of the wrist
- 2 | Metacarpo-phalangeal flexion
- 3 | Thumb adduction



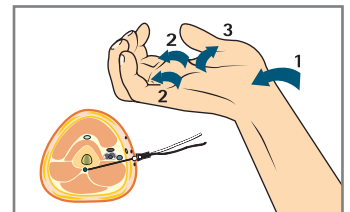

Motor response to radial nerve stimulation

- 1 | Wrist extension
- 2 | Metacarpo-phalangeal extension
- 3 | Thumb adduction



1



2



3

- 1 | Stimuplex® HNS 12
- 2 | Contiplex® S Ultra 360, Stimuplex® Ultra 360, Contiplex® Tuohy Ultra 360

- 3 | Stimuplex® Pen



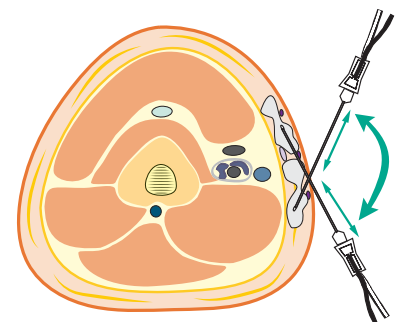

Infiltration of the medial cutaneous nerve of the arm and the forearm

Regional Anesthesia Lower Extremity

Sciatic Nerve Block: Posterior Approach



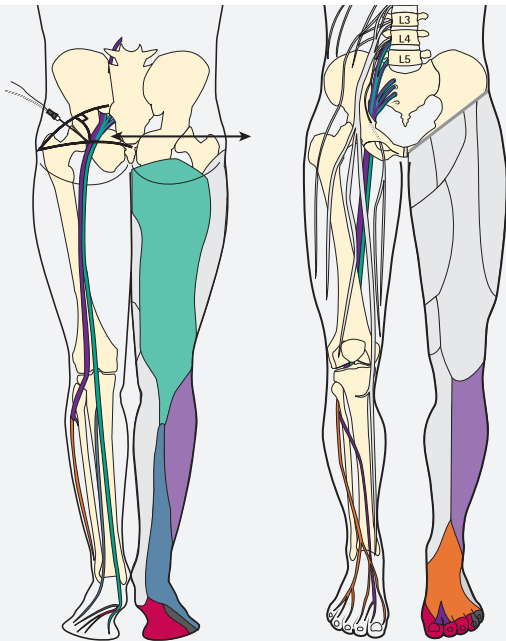

- Tibial nerve
- Posterior cutaneous nerve of thigh
- Medial plantar nerve
- Lateral plantar nerve
- Sural nerve
- Common peroneal nerve
- Lateral cutaneous nerve of calf
- Superficial peroneal nerve
- Deep peroneal nerve

Cross section of upper leg at level of head of femur

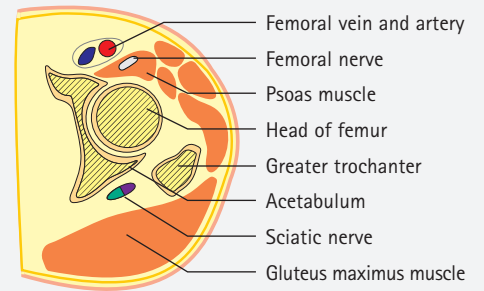

Reference

J.-J. Eledjam: M.D.; PH.D Professor of University Hospital, Nimes |
Dr. B. Bassoul: MD; Clinique Beau Soleil, Montpellier |
Dr. J. Teissier: MD; DESC Surgery Orthopedics, Montpellier

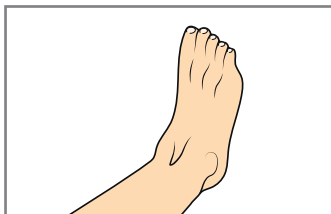

Foot in neutral position

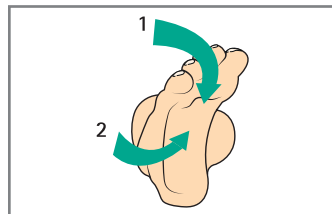

■ Motor response to tibial nerve stimulation

- 1 | Plantar flexion of foot and toes
- 2 | Inversion of foot



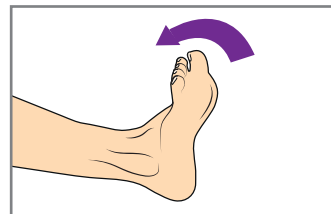

■ Motor response to deep peroneal nerve stimulation



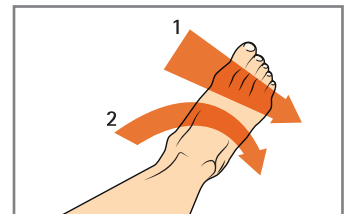

■ Motor response to superficial peroneal nerve stimulation

- 1 | Abduction of foot
- 2 | Eversion of foot



1



2



3

- 1 | Stimuplex® HNS 12
- 2 | Contiplex® S Ultra 360,
Stimuplex® Ultra 360,
Contiplex® Tuohy Ultra 360

- 3 | Stimuplex® Pen



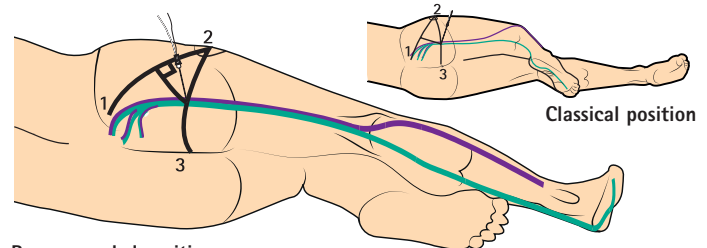

Recommended position

- 1 | Posterior superior iliac spine
- 2 | Greater trochanter
- 3 | Sacral hiatus